Serum Gamma glutamyl transferase and Alkaline phosphatase in Acute Cholecystitis

Thapa PB, 1 Maharjan DK, 1 Suwal B, 1 Byanjankar B, 1 Singh DR1

¹Department of General Surgery, Kathmandu Medical College Teaching Hospital, Kathmandu, Nepal.

ABSTRACT

Background: The serum level of gamma glutaryl transferase and alkaline phosphatase is raised in acute calculus cholecystitis and common bile duct stone. However, the rise in serum level of these enzymes in acute cholecystitis implies stone in the common bile duct is not well studied. Thus, it may lead to retained CBD stone on one side and unnecessary CBD exploration on the other during emergencylaparoscopic cholecystectomy. The objective of the study is to predict presence of CBD stone by assessing serum level ofgamma-glutamyltransferase (gamma-GT)and alkaline phosphatase.

Methods: A prospective study was designed which included 40 patients with clinically diagnosed and radiologically confirmed acute cholecystitis and 40 patients who had choledocholithiasis with or without cholangitis. Their serumgamma glutaryl transferase and alkaline phosphatase were analyzed.

Results: Both acute cholecystitis and CBD pathology had significant increase in alkaline phosphatase (p-value: 0.05). However, in acute cholecystitis there was 1.69±0.118 fold increase and in CBD pathology there was 2.5±0.57 fold increase in alkaline phosphatase than normal. (130 IU /L). There was no statistically significant difference ingamma-GT in both acute cholecystitis and CBD pathology(p-value: 0.390). However it increases by 2.8±0.47fold in acute cholecystitis and by 2.2±0.16 in CBD pathology(p value: 0.627).

Conclusions: Although there is rise in serumY-GT and alkaline phosphatase level in acute cholecystitis and CBD stone, only more than 2.5 fold rise in serum alkaline phosphatase level predicts CBD stone.

Key: words:acute cholecystitis, alkaline phosphatase, common bile duct stone, gamma glutaryl transferase

INTRODUCTION

Laparoscopic cholecystectomy is an established treatment modality for acute cholecystitis. However, 10-15% of patients with symptomatic gall stones undergoing cholecystectomymight have associated common bile duct stone.²⁻⁵ Hence, preoperative evaluation are done and choledocholithiasis may be suspected if a patient with gall stone have jaundice, cholestatic liver function test and with abnormal ultrasonography. However, ultrasonography of abdomen to detect CBD

stones have sensitivity of 25-58 % and specificities of 68% to 91% 6-10 despite dilated common bile duct which may be due to obscuration of the distal duct by overlying bowel gas, small stones in a nondilated bile duct and misdiagnosis of soft pigment or an impacted stone as a tumor. Proper selection of patients for furtherbiliary imaging like MRCP, ERCP, and IOC to exclude CBD stones is crucial to minimize patient morbidity and institutional cost. Clinical correlation with liver enzymes, as well as

Correspondence: Dr. Prabin Bikram Thapa, Department of General Surgery, Kathmandu Medical College Teaching Hospital, Baburam Sadak, Sinamangal, Kathmandu, Nepal. Email: prabin_bt@rediff.mail, Phone: 9851002303

USG findings, helps in establishing the pretest probability of CBD stones. Studies have shown that there is raised serum bilirubin level including alkaline phosphatase,tr ansaminases enzyme and gamma-glutamyltransferase (gamma-GT) level in acute cholecystitis, which might suggest further clinical implications of investigations like MRCP, ERCP orintraoperative cholangiogram to rule out CBD stone or perform unnecessary CBD exploration for suspected stone.11-14 However, in acute calculus cholecystitis without radiological CBD stones, prediction of CBD stones with relation to liver function test has notbeen well studied.

Thus to overcome expensive and intervening investigations or getting chance of under treatment this study is designed to predict presence of CBD stone by assessing serum level of gamma-glutamyltransferase (gamma-GT) and alkaline phosphatase.

METHODS

A prospective case control study was conducted in Department of Surgery, Kathmandu Medical College Teaching Hospital from 1st Jan 2008 to 30th August 2008. The ethica approval from ethical committee was taken. Total 80 patientswere enrolled in this study. Forty patients were clinically diagnosed and radiologically confirmed acutecalculus cholecystitis without choledocholithiasis. Another group consisted of 40 patients with radiologically diagnosed choledocholithiasis with or without cholangitis and biliary pancreatitis.

Exclusion criteria were acalculus cholecystitis, acute cholecystitis with incomplete radiological evaluation of CBD. In all patient beside other pre-operative investigations, complete liver functions test were sent and only serum gamma-glutamyltransferase (normal value: 90IU/L) and alkaline phosphatase levels (normal value: 130 IU/L) were evaluated and compared. The statistical packages for social sciences (SPSS) version 11.5 version was used and statistical analysis done using paired t-test

RESULTS

In this study, both in acute cholecystitis and CBD pathology, there was significant increase in alkaline phosphatase than normal (130 IU/L) (p-value: 0.05) (Table1). However, there was rise in serum alkaline phosphatase by 2.5±0.57 fold than normal value (130 IU/L) in CBD stone disease while it raised by 1.69±0.118 fold in acute cholecystitis (Figure 1, 2).

Beside there is no statistically significant difference in GGT in both acute cholecystitis and CBD pathology(pvalue: 0.390). However it increases by 2.8±0.47 fold in acute cholecystitis and by 2.2±0.16 in CBD pathology(p value: 0.627).

Table 1. Serum alkaline phosphatase and gammaglutamyltransferase inacute cholecystitis and CBD pathology.

P			
	Acute cholecystitis N=40	CBD pathology N=40	P value*
Mean Serum Alkaline phosphatase ± SE	215.70±15.12	394.15±60.21	0.05
Mean Serum Gamma- Glutamyl transferase (gamma-GT) ± S.E.	90.60±15.69	106.90±10.44	0.390

^{*}paired t-test

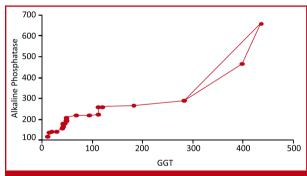

Figure 1. Alkaline phosphatase and gamma-Glutamyl transferase(gamma-GT) in acute cholecystitis

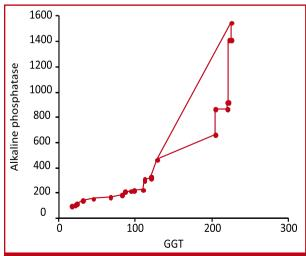

Figure 2. Alkaline phosphatase and gammaglutamyltransferase (gamma-GT) in CBD pathology.

DISCUSSIONS

Liver function test has been used as a routine preoperative evaluation for gallbladder surgery as a tool to check for functional status of the liver. Moreover, it has been used to predict CBD stones along with clinical history of jaundice, raised level of bilirubin, alkaline phosphatase and gamma-glutamyl transferase with ultrasonography of abdomen with dilated CBD stones indicating obstructive biliary outflowafter stratification with positive predictable value ranging from 18% (without predictors) to 94% (with positive predictors). 15-17 Though elevated serum alkaline phosphatase only exhibit positive likelihood ratio of less than three, 18 it is cost effective tool for predicting CBD stone along with other parameters. In our study there was rise in serum alkaline phosphatase level by 2.5±0.57 fold than normal value (130 IU /L) in CBD stone disease while it raised by 1.69±0.118 fold in acute cholecystitis with significant statistical difference. So if serum alkaline phosphatase is more than 2.5 folds higher than normal value, we could predict CBD stones.

However, alkaline phosphatase is non-specific indicator of cholestatic liver disease because of multiple sources like bone and placenta beside its production from biliary canalicular membrane¹⁹ hence together with determination of more specific hepatic enzymes such as gamma-glutamyl transferase, it helps to predict cholestasis. Hence in our study both alkaline phosphatase and gamma -glutamyl transferase had to be raised for inclusion criteria to minimize this error.

Similarly, gamma-GT level more than 90 IU/L is considered being high risk to have stone in CBD though not statistically significant in our study which is supported by many series. 20-24

It is better to predict CBD stones preoperatively with simple cost effective means in order to avoid retained stone in one hand and avoid expensive investigation and unwanted intervention either choledochotomy or ERCP on other hand.

Though MRCP has excellent overall sensitivity 95% and specificity 97% for demonstrating the level and the presence of biliary obstruction, 25 it is expensive as it cost \$135 which exceeds the total cost of laparoscopic surgery in our institute. Thus, it is not economically viable. ERCP had a sensitivity of 90%, a specificity of 98%, and an accuracy of 96% in the evaluation of CBD stones when IOC was used as the reference. 26 However, large prospective case series have found overall complication rates of 5% to 10% and mortality rates of 0.02% to 0.5% after diagnostic and therapeutic ERCP. 27-30 Intraoperative cholangiogram though recommended by some surgeons, it is time consuming and has a sensitivity of 87% and a specificity of 98% in the detection of CBD stones, 31,32 moreoverpatients are exposed to radiation hazards and are difficult to interpret.33 So the authors have made a practice to investigate further to rule out CBD stone if and only serum alkaline phosphatase is more than 2.5 times the normal value.

Although the study was conducted with a small sample size and at a local institute, further studies are recommended in a multicentric approach to validate the finding of the study and provide further evidence.

CONCLUSIONS

Serum alkaline phosphatase level is raised in acute calculus cholecystitis and CBD stone disease. But stone in CBD is predicted only if its level is raised by 2.5 times the normal value. GGT level is also raised in both clinical conditions. However it doesn't predict stone in CBD.

REFERENCES

- 1. Kiviluoto T, Sirén J, Luukkonen P, Kivilaakso E. Randomised trial of laparoscopic versus open cholecystectomy for acute and gangrenous cholecystitis. Lancet. 1998 Jan 31;351(9099):321-5.
- 2. Hunter JG. Laparoscopic transcystic common bile duct exploration. Am J Surg. 1992 Jan;163(1):53-6; discussion 57-8.
- 3. Cranley B, Logan H. Exploration of the common bile duct--the relevance of the clinical picture and the importance of peroperative cholangiography. Br J Surg. 1980 Dec;67(12):869-72.
- 4. Soltan HM, Kow L, Toouli J. A simple scoring system for predicting bile duct stones in patients with cholelithiasis. J Gastrointest Surg. 2001 Jul-Aug; 5(4): 434-7.
- 5. Sutton D. Ultrasound. In: Sutton D, editor. A textbook of radiology and imaging. 4th ed. Edinburgh: Churchill Livingston; 1987. p. 1773-809.
- Taylor KJ, Rosenfield AT, Spiro HM. Diagnostic accuracy of gray scale ultrasongraphy for the jaundiced patient. A report of 275 cases. Arch Intern Med. 1979 Jan; 139(1):60-3.
- 7. Lapis JL, Orlando RC, Mittelstaedt CA, Staab EV. Ultrasonography in the diagnosis of obstructive jaundice. Ann Intern Med. 1978 Jul;89(1):61-3.
- 8. Morris A, Fawcitt RA, Wood R, Forbes WS, Isherwood I, Marsh MN. Computed tomography, ultrasound, and cholestatic jaundice. Gut. 1978;19:685-8.
- Vallon AG, Lees WR, Cotton PB. Grey-scale ultrasonography in cholestatic jaundice. Gut. 1979;20:51-4.
- 10. Baron RL, Stanley RJ, Lee JK, Koehler RE, Melson GL, Balfe DM et al. A prospective comparison of the evaluation of biliary obstruction using computed tomography and ultrasonography. Radiology. 1982 Oct;145(1):91-8.

- 11. Saltzstein E, Peacock J, Thomas M. Preoperative bilirubin, alkaline phosphatase, and amylase levels as predictors of common duct stones. Surg Gynecol Obstet. 1982;154:381-4.
- 12. Reiss R, Deutsch A, Nudelman I, Kott I. Statistical value of various clinical parameters in predicting the presence of choledochal stones. Surg Gynecol Obstet. 1984;159:273-6.
- 13. Hauer-Jensen M, Karesen R, Nygaard K, et al. Predictive ability of choledocholithiasis indicators: a prospective evaluation. Ann Surg. 1985;202:64-8.
- 14. Tse F, Barkun J, Barkun A. Laparoscopic cholecystectomy: elective evaluation of suspected choledocholithiasis Gastrointestinal Endos. 2004;60(3):437-48.
- 15. Barkun AN, Barkun JS, Fried GM, Ghitulescu G, Steinmetz O, Pham C, et al. Useful predictors of bile duct stones in patients undergoing laparoscopic cholecystectomy. McGill Gallstone Treatment Group. Ann Surg. 1994;220:32-9.
- 16. Onken JE, Brazer SR, Eisen GM, Williams DM, Bouras EP, DeLong ER, et al. Predicting the presence of choledocholithiasis in patients with symptomatic cholelithiasis. Am J Gastroenterol. 1996:91:762-7.
- 17. Kim KH, Kim W, Lee HI, Sung CK. Prediction of common bile duct stones: its validation in laparoscopic cholecystectomy. $He patogastroenterology.\ 1997;\ 44:1574-9.$
- 18. Abboud PA, Malet PF, Berlin JA, Staroscik R, Cabana MD, Clarke JR, et al. Predictors of common bile duct stones prior to cholecystectomy: a meta-analysis. Gastrointest Endosc. 1996;44:450-5.
- 19. Brensilver HL, Kaplan MM. Significance of elevated liver alkaline phosphatase in serum. 1975 Gastroenterology. 68: 1556,
- 20. Whitfield JB, Pounder RE, Neale G, Moss DW. Serum gammaglutamyl transpeptidase activity in liver disease. Gut. 1972;13:702-
- 21. Anciaux ML, Pelletier G, Attali P, et al. Prospective study of clinical and biochemical features of symptomatic choledocholithiasis. Dig Dis Sci. 1986;31:449-53.
- 22. Padda M. S., Singh S., Tang S. J, Rockey D. C Liver test patterns in patients with acute calculus cholecystitis and/or choledocholithiasis. Aliment Pharmacol Ther. 2009:29(9);1011-8.

- 23. Neoptolemos JP, London N, Bailey I, et al. The role of clinical and biochemical criteria and endoscopic retrograde cholangiopancreatography in the urgent diagnosis of common bile duct stones in acute pancreatitis. Surgery. 1986;100:732-42.
- 24. Peng WK, Sheikh Z, Paterson-Brown S, Nixon SJ. Role of liver function tests in predicting common bile duct stones in acute calculous cholecystitis. Br J Surg 2005;92:1241-7.
- 25. Romagnuolo J, Bardou M, Rahme E, Joseph L, Reinhold C, Barkun AN. Magnetic resonance cholangiopancreatography: a meta-analysis of test performance in suspected biliary disease. Ann Intern Med. 2003;139:547-57.
- 26. Frey CF, Burbige EJ, Meinke WB, Pullos TG, Wong HN, Hickman DM, et al. Endoscopic retrograde cholangiopancreatography. Am J Surg. 1982;144:109-4.
- 27. Cotton PB, Lehman G, Vennes J, Geenen JE, Russell RC, Meyers WC, et al. Endoscopic sphincterotomy complications and their management: an attempt at consensus. Gastrointest Endosc. 1991;37:383-93.
- 28. Loperfido S, Angelini G, Benedetti G, Chilovi F, Costan F, De Berardinis F, et al. Major early complications from diagnostic and therapeutic ERCP: a prospective multicenter study. Gastrointest Endosc. 1998;48:1-10.
- 29. Freeman ML, Nelson DB, Sherman S, Haber GB, Herman ME, Dorsher PJ, et al. Complications of endoscopic biliary sphincterotomy. N Engl J Med. 1996; 335:909-18.
- 30. Masci E, Toti G, Mariani A, Curioni S, Lomazzi A, Dinelli M, et al. Complications of diagnostic and therapeutic ERCP: a prospective multicenter study. Am J Gastroenterol 2001;96:417-23.
- 31. Barteau JA, Castro D, Arregui ME, Tetik C. A comparison of intraoperative ultrasound versus cholangiography in the evaluation of the common bile duct during laparoscopic cholecystectomy. Surg Endosc. 1995;9:490-6.
- 32. Catheline J, Rizk N, Champault G. A comparison of laparoscopic ultrasound versus cholangiography in the evaluation of the biliary tree during laparoscopic cholecystectomy. Eur J Ultrasound. 1999;10:1-9.
- 33. Del Santo P, Kazarian K, Rogers JF, et al. Prediction of operative cholangiography in patients undergoing elective cholecystectomy with routine liver function chemistries. Surgery. 1985;98:7-11.